

Fredericksburg Clinic

Sex: Female

Name: Riley, Charlotte

Referring Physician:

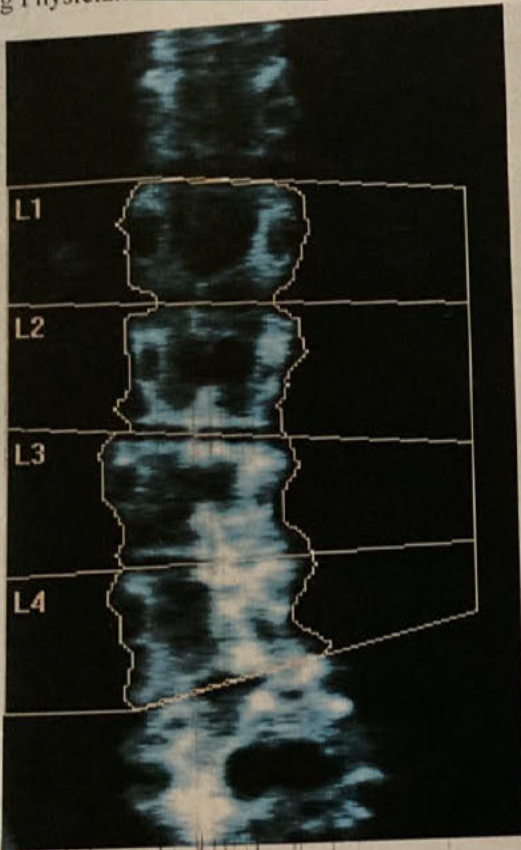

Image not for diagnostic use
116 x 132

Scan Information:

Scan Date: December 31, 2019
Scan Type: f Lumbar Spine
Analysis: December 31, 2019 09:38 Version 13.6.0.5
Operator: ND
Model: Horizon Ci (S/N 302959M)
Comment:

L1-L4



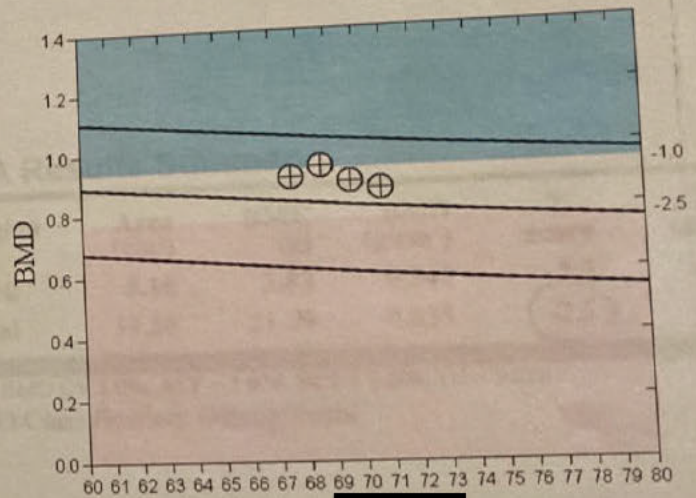

T-score vs. White Female. Source:2012 BMDCS/Hologic Z-score vs. White F
Source:2012 BMDCS/Hologic

DXA Results Summary: L1-L4

Scan Date	Age	BMD (g/cm ²)	T - score	BMD Change vs Baseline	BMD Change vs Previous
12/31/2019		0.872	-1.6	-4.5%*	-2.7%*
11/27/2018		0.897	-1.4	-1.9%	-5.5%*
11/14/2017		0.949	-0.9	3.8%*	3.8%*
01/18/2016		0.914	-1.2		

* denotes significance at 95% confidence level, LSC is 0.022 g/cm²

Sex: Female

Name: Riley, Charlotte

Referring Physician

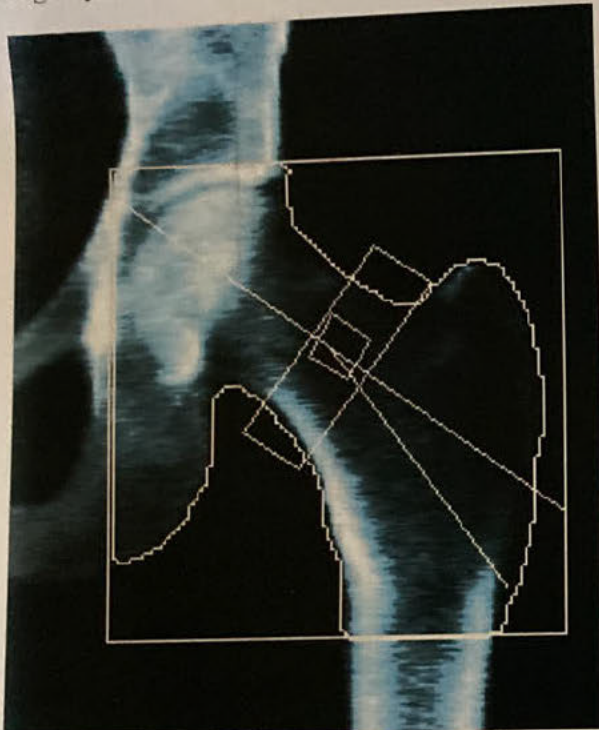

Image not for diagnostic use
98 x 102
NECK: 49 x 15

Scan Information:

Scan Date: December 31, 2019 ID: A12311903
Scan Type: f Left Hip
Analysis: December 31, 2019 09:39 Version 13.6.0.5
Hip
Operator: ND
Model: Horizon Ci (S/N 302959M)
Comment:



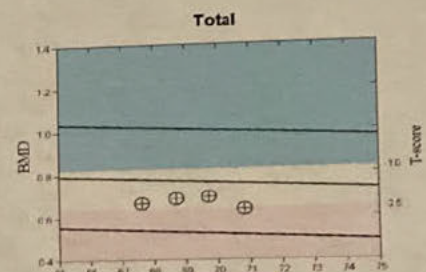

T-score vs. White Female. Source:2012 BMDCS/NHANES White Female. Z-score vs. White Female. Source:2012 BMDCS/NHANES White Female.

10-year Fracture Risk

FRAX not reported because:

Some T-score for Spine Total or Hip Total or Femoral Neck at or below -2.5

DXA Results Summary:

Scan Date	Age	BMD (g/cm ²)	T-score	BMD Change vs Baseline	BMD Change vs Previous
12/31/2019		0.635	-2.5	-4.5%*	-8.3%*
11/27/2018		0.692	-2.1	4.1%	1.0%
11/14/2017		0.685	-2.1	3.0%	3.0%
10/18/2016		0.665	-2.3		

*Denotes significance at 95% confidence level, LSC is 0.027 g/cm²